Open Access Full Text Article

History of Morgellons disease: from delusion to definition

Marianne J Middelveen¹ Melissa C Fesler² Raphael B Stricker²

¹Atkins Veterinary Services, Calgary, AB, Canada; ²Union Square Medical Associates, San Francisco, CA, USA



Correspondence: Raphael B Stricker Union Square Medical Associates, 450 Sutter Street – suite 1504, San Francisco, CA 94108, USA Tel +1 415 399 1035 Email rstricker@usmamed.com



Abstract: Morgellons disease (MD) is a skin condition characterized by the presence of multicolored filaments that lie under, are embedded in, or project from skin. Although the condition may have a longer history, disease matching the above description was first reported in the US in 2002. Since that time, the condition that we know as MD has become a polemic topic. Because individuals afflicted with the disease may have crawling or stinging sensations and sometimes believe they have an insect or parasite infestation, most medical practitioners consider MD a purely delusional disorder. Clinical studies supporting the hypothesis that MD is exclusively delusional in origin have considerable methodological flaws and often neglect the fact that mental disorders can result from underlying somatic illness. In contrast, rigorous experimental investigations show that this skin affliction results from a physiological response to the presence of an infectious agent. Recent studies from that point of view show an association between MD and spirochetal infection in humans, cattle, and dogs. These investigations have determined that the cutaneous filaments are not implanted textile fibers, but are composed of the cellular proteins keratin and collagen and result from overproduction of these filaments in response to spirochetal infection. Further studies of the genetics, pathogenesis, and treatment of MD are warranted.

Keywords: Morgellons disease, dermopathy, Lyme disease, Borrelia burgdorferi, spirochetes

Introduction

Morgellons disease (MD) is a disfiguring and perplexing skin condition associated with spirochetal infection and tick-borne illness.^{1–7} This poorly understood condition has a worldwide distribution, with estimated self-reported cases numbering over 14,000 in 2009.⁵ Since that time, there has been an increasing number of individuals reported to be afflicted with this disorder (C Casey, Charles E Holman Morgellons Disease Foundation, personal communication, 2017). The distinguishing diagnostic feature of MD is spontaneously appearing ulcerative skin lesions that contain unusual filaments lying under, embedded in, or projecting from the skin. The characteristic filaments are microscopic, visually resembling textile fibers, and are white, black, or a more vibrant color, such as red or blue.^{1–7} In addition to fiber production, some patients may experience formication, described as stinging, biting, creeping and crawling sensations. The symptoms of MD are not limited to the skin. MD patients experience a variety of systemic manifestations, such as fatigue, joint pain, cardiac complications, cognitive difficulties, and neuropathy, all symptoms that are commonly reported by Lyme disease (LD) patients.^{1–7}

71

© © © 2018 Middelveen et al. This work is published and licensed by Dove Medical Press Limited. The full terms of this license are available at https://www.dovepress.com/terms. php and incorporate the (treative Commons Attribution – Non Commercial (unported, v3.0) License (http://creativecommons.org/licenses/by-nd/3.0). By accessing the work you hereby accept the Terms. Non-commercial uses of the work are permitted without any further permission from Dove Medical Press Limited, provided the work is properly attributed. For permission for commercial use of this work, please see paragraphs 4.2 and 5 of our Terms (https://www.dovepress.com/terms.php).

History

The name "Morgellons" (pronounced with either a hard or soft "g") comes from a letter written in 1674 by Sir Thomas Browne, an English physician. The letter contains a brief description of a skin disease in French children:

Hairs which have most amused me have not been in the face or head, but on the back, and not in men but children, as I long ago observed in that endemial distemper of little children in Languedock, called the Morgellons, wherein they critically break out with harsh hairs on their backs, which takes off the unquiet symptoms of the disease, and delivers them from coughs and convulsions.⁸

Browne's description of "the Morgellons" and other historical accounts of similar maladies date from 1544–1884 and were found in Browne's library in 1935 by Kellett, who then summarized and discussed them.⁸

The accounts by Browne and others were likely referring to a heterogeneous group of skin conditions that may have differed from the skin condition that we refer to as MD today. These early accounts describe primarily childhood illnesses, many of which were associated with convulsions. There is mention of hairs, worms (with black protruding heads), or comedones that protruded from the skin, primarily on the arms, legs, and back, and at that time there was much debate as to whether these objects were animate or inanimate.8 Ettmüller, for example, provided a drawing of infesting organisms that look like various arthropods, some resembling scabies mites, while the famous Dutch microscopist Leuvenhoeck concluded that such objects were inanimate.8 In 1894, Thibierge described patients who had erroneous and unshakeable beliefs of skin infestation by parasites, and proposed the name "acarophobia".9,10 In 1946, Wilson and Miller suggested that "acarophobia" should be replaced by the name "delusions of parasitosis" (DOP).^{10,11}

From 1902 to 1938, case studies describing "parasitophobias" or "dermatological hypochondriasis" that resulted in delusional interpretation of skin sensations were published sporadically.^{12–20} However, as early as 1935, an association between spirochetal infection and DOP was documented by the French physician Vié, who reported that six of eight of the subjects in his case studies had syphilis.¹⁸ In 1938, a pivotal narrative of DOP was published by Ekbom, a series of case studies describing patients who had sensations of movement and the belief that insects were crawling on or under skin. Ekbom felt that determining the underlying cause of the formication was important, stating that "it is the underlying illness that determines the overall presentation of the beliefs" and "it is perhaps too simple that the parasitophobias should be considered as mental illness and nothing more".²⁰ Interestingly, like Vié, Ekbom found that spirochetal infection was present in his patient cohort, and three of Ekbom's seven patients had documented cases of syphilis. Despite the fact that syphilis was considered rare in Sweden, Ekbom did not believe that spirochetal infection was a contributing factor.²⁰

Ekbom reported that the skin sensations consisted mostly of itching, but also that there was a feeling that something was crawling on or under the skin, and that stabbing and biting sensations could also occur. He mentioned that in such cases, "little animal" specimens were sometimes brought in by patients to show to physicians and that such collections consisted of "little hairs, little threads, grains of sand, and skin scales". He noted that apart from delusional ideas of infestation, no consistent mental problems were present.²⁰ Although Ekbom could not find any arthropods, parasites, or other microscopic animals, it is important to note that he found hairs, "little threads", and "grains of sand" in patient specimens. His description is consistent with the findings of unusual hairs, fibers, and hardened comedo-like dermatological objects that we see in MD specimens.²⁰ Such objects will be discussed in depth later in this report.

It is possible that patients in the case studies written by other physicians and mentioned by Ekbom had syphilis or other spirochetal infections. The causative agent of syphilis was first reported in 1905 by Fritz Schaudinn and Erich Hoffmann, who used dark-field microscopy and described spiral-shaped bacteria – *Spirochaeta pallida* – now called *Treponema pallidum*.²¹ The first test for syphilis was developed shortly afterward in 1906 by German physician and bacteriologist August von Wassermann. The Wassermann test was a complement-fixation test that detected antibodies reactive to the syphilis spirochete. The Wassermann tests performed in the 1920s and 1930s lacked accuracy,^{22,23} and cases of syphilis among patients with delusional parasitosis (DP) may have gone unacknowledged as a result.

Regardless of the test accuracy for syphilis, it is possible that some of the patients described in these historical case studies may have been infected with *Borrelia* spp., other treponemes or *Leptospira* spp. *B. burgdorferi* (Bb) is not a new organism: the earliest known case dates back 5,300 years in the mummy dubbed Ötzi,²⁴ and *Borrelia* DNA was also detected in two museum specimens of the white-footed mouse, *Peromyscus leucopus*, collected in 1894.²⁵ Spirochetes resembling *Borrelia* have also been found in amberfossilized ticks from 15–20 million years ago.²⁶ Therefore, spirochetal infections associated with MD may have occurred

periodically hundreds or even thousands of years ago in human history, yet have gone unrecognized and unreported.

There is a brief mention of "the Morgellons" by Emslie-Smith in 1946, where he proposes that the condition was a form of myiasis caused by the larva of a *Hypoderma* species, although his account did not provide convincing evidence to support his theory.²⁷ In a 1983 lecture, Lyell described a survey of several hundred dermatologists treating patients with DOP who reported that many of their patients exhibited specimens in matchboxes, baggies, scraps of paper, or photographs. Lyell labeled this practice the "matchbox sign".²⁸ The survey was reported in a short editorial in the *Lancet*,¹⁰ after which the "matchbox sign" was adopted by dermatologists as being proof of delusional mental illness.^{29–31} Likewise, the manipulation of skin to extract specimens for relief was also considered to be proof of having a delusional disorder, and this practice was labeled "the tweezer sign".²⁹

After Emslie-Smith's mention of MD in 1946, there were no significant references to MD in medical literature until 2002. In 2001, biologist Mary Leitao noted nonhealing lesions on her young son, who complained that he had "bugs" under his skin. She removed a scab, and upon magnification she did not see arthropods or parasites, but she did see embedded blue and red filaments. Leitao searched the Internet looking for similar conditions, and Browne's description bore a resemblance to her son's condition, so she appropriated the name.^{1,2} Leitao subsequently founded the not-for-profit Morgellons Research Foundation (MRF). The MRF website included a database where those with the disorder could self-report their skin and systemic symptoms.⁵

Leitao did not get answers from the mainstream medical establishment. She had sought help from many doctors, including Fred Heldrich, a Johns Hopkins pediatrician, who arrived at the conclusion that Leitao should not use her son to "explore the problem" and that she could benefit from a psychiatric evaluation.³² Leitao gathered a group of patient advocates, medical practitioners, physicians, and nurses into a volunteer board of directors, which included Georgia-based pediatrician Greg Smith, Texas-based nurse practitioner Virginia Savely, patient advocates Charles E Holman and Cindy Casey-Holman, and former National Aeronautics and Space Administration (NASA) physician and researcher William Harvey³² (C Casey, Charles E Holman Morgellons Disease Foundation, personal communication 2017). Leitao also sought help from Randy Wymore, a pharmacology professor at Oklahoma State University.32

In 2006, Dan Rutz, a spokesman for the US Centers for Disease Control and Prevention (CDC) contacted Leitao

and said that the CDC would form a task force to investigate MD, declaring that "these people deserve more than to be blown off".³² The CDC published their study results in 2012, declaring that MD was "similar to more commonly recognized conditions, such as delusional infestation [DI]".³³ As of 2012, Leitao had withdrawn from the public eye and closed the MRF. The website run by the MRF is no longer active, and the domain name was taken over by others, now promoting fringe etiologic theories of MD.

Diagnosing MD

In light of previous studies of MD,^{1–7} a case definition for MD is proposed: a somatic LD-like illness associated with spontaneously appearing, slowly healing, filamentous, ulcerative skin lesions, with the key diagnostic criterion being colored, white, or black filaments protruding from or embedded in skin. Patients diagnosed with MD, either by self-diagnosis or by a health care practitioner, are not a homogeneous group, thus highlighting the need for a universally accepted case definition.

Filaments in MD lesions usually require magnification of $50 \times$ or more to be seen, and at that magnification they can be mistaken for textile fibers. Health care providers need to be objective when viewing these fibers: a patient must have unusual filaments visible under $50 \times$ magnification or higher (as opposed to the magnification of $10 \times$ normally used in dermatology) and embedded in or extruding from skin to be diagnosed with MD. The filaments are relatively easy to see with proper visualization tools, and detectable fibers should not be automatically dismissed as "self-implanted" or composed of synthetic substances without an appropriate evaluation. Mental health status is not a diagnostic factor in MD cases, as outlined herein.

Controversy

Unlike Ekbom, who was concerned about the underlying cause of DP,⁸ many modern-day practitioners and scientists have ignored the potential underlying causes responsible for formication and beliefs of infestation. It is easier to declare mental illness the exclusive etiologic cause, thus blaming the patient, when confronted with perplexing symptoms that the practitioner cannot explain. However, it is irresponsible to label a patient delusional without an appropriate psychiatric evaluation, and if mental illness is present a physician should bear in mind that an underlying infectious process can cause a pathological response resulting in mental illness.

A PubMed search using the keyword "Morgellons" yielded 58 articles, the earliest dating from 1946. From 2006

Dovepress

to present, medical literature is divided into two polarized points of view. One point of view is that MD is a form of delusional mental illness, and the other is that underlying spirochetal infection causes a filamentous dermopathy that is accompanied by an array of LD-like multisystem symptoms that may or may not include neuropsychiatric symptoms. There are approximately 40 papers in the medical literature proposing that MD is purely a delusional disorder, and only a quarter of that figure proposing that MD has an infectious etiology.

Diagnosing delusional disorder

The American Psychiatric Association's *Diagnostic and Statistical Manual of Mental Disorders* (DSM)-V makes no mention of a diagnosis of DOP. The closest diagnosis is Delusional disorder 297.1 (F22), somatic type, which is defined thus:

- presence of one or more delusions with a duration of one month or longer
- criteria for schizophrenia have never been met (note hallucinations if present are not prominent and are related to the delusional theme eg, the sensation of being infected with insects is associated with delusions of infestation)
- apart from the impact of the delusion(s) or its ramifications, functioning is not markedly impaired, and behavior is not obviously bizarre or odd
- if manic or major depressive episodes have occurred, these have been brief relative to the duration of the delusional periods
- the disturbance is not better explained by another mental disorder, such as obsessive compulsive disorder, and is not due to the physiological effects of a substance or medication or another medical condition.³⁴

Somatic-type delusional disorders manifest with core beliefs concerning bodily functions or sensations. Manschreck stated that the diagnosis of delusional disorder should be a diagnosis of exclusion, and he outlined three steps for evaluating patients with delusions. The first step is to establish if pathology is present. This step requires clinical judgment to distinguish among a true observation, a firm belief, an overvalued idea, and a delusion.³⁵ He states that a comment that at first appears delusional can prove to be factual, and some reports that seem believable may later be found to be delusional. Therefore, he recommended that rather than the truth or falseness of a belief, the extremeness or inappropriateness of a patient's behavior may be the determining factor leading to a diagnosis of delusional disorder.^{35,36} In other words, one must first establish that a belief is delusional, and not the result of an underlying somatic illness.

The second step involves determining if characteristics associated with delusions, such as confusion, agitation, perceptual disturbances, physical symptoms, and mood abnormalities are present.³⁵ The third step is performing a systematic differential diagnosis, including a thorough history, mental status examination, and laboratory/radiological evaluation to rule out other medical and psychiatric conditions that present with delusions.³⁵ The status examination, including cognitive status, is usually normal, except for the delusional beliefs: memory and cognition are intact.37 Auditory or visual hallucinations are indicative of more severe psychotic disorders, such as schizophrenia, and suggest exclusion of a delusional disorder.³⁷ The differential diagnosis should exclude medical conditions that can cause delusions, such as neurodegenerative or other central nervous system disorders, vascular diseases, vitamin deficiencies, medications, metabolic and endocrine disorders, toxins, and infectious diseases.³⁷ Note that spirochetal infections such as syphilis and LD could cause symptoms that fall into this category.

Evidence supporting the hypothesis of DP

Among reports that promote a delusional etiology for MD, there are a number of review articles, opinion pieces, or editorial letters.^{29,30,38–53} These do not provide any new research or clinical evidence to support the claims that MD is a delusional disorder, but they do present common discussion themes that are frequently reiterated in case studies and research papers.^{54–76} Common discussion themes are:

- MD is a delusional disorder^{29,30,38–76}
- MD is a variation of DOP, DP, or DI^{29,30,38–76}
- MD is defined as the fixed, unshakable belief, despite lack of medical evidence, of being infested with microscopic organisms or inanimate objects^{29,30,38–76}
- the presentation of specimens in or out of a container, whether it be a matchbox, small plastic bag, paper, pill container, or photographic image, etc, is diagnostic of DOP, DP, or DI^{29–31,52,55,59–62,64,66,70,71}
- patients with MD tend to have psychiatric comorbidities^{74,68}
- MD is a mass delusional mental illness afflicting primarily middle-aged Caucasian females^{68,69,74,76}
- delusions of infestation are spread from person to person and transmitted by the Internet^{30,39,41,51,52,54,58,60}
- antipsychotic drugs are the treatment of choice for MD^{29,30,38-62,64-76}

- electroconvulsive therapy is an acceptable treatment for MD^{30,52}
- establishing rapport to gain confidence and trust helps convince patients to take antipsychotic drugs^{30,39,41,49,54,58,60}
- using the word "Morgellons" in dialogue with patients can help establish rapport and trust^{30,39,41,54,58,60}
- it is acceptable for dermatologists to diagnose delusional disorder and prescribe antipsychotic medication^{51,56}
- use of deceptive dialogue and strategies aimed at convincing patients to take antipsychotic drugs is a justifiable practice^{41,50,54,60,65}
- if a patient's friend(s) or family member(s) also observe a subject's dermatological lesions and believe the evidence, then they too are considered to share the delusional belief, and the delusion is considered to have been transmitted from one individual to another;^{30,51,54,68} the belief shared by two people that there are organisms present in the skin is called folie à deux (madness of two); folie à trois, folie à quatre, or folie à cinq are shared beliefs by three, four, or five people, respectively; and shared belief in a family is folie à famille.^{30,51,54,68}

A PubMed search using the keyword "Morgellons" identified 18 publications consisting of case studies of between one and six patients. Table 1 provides a summary of the case studies. Most of these patients clearly do not meet the case definition of MD. Case studies provide useful anecdotal evidence, but they have limitations. Of these case studies, the majority do not mention the observation of fibers being present in or projecting from the skin (the key defining criterion for MD), nor do they mention whether the attending health care professional looked for filaments in the skin at magnification of $50 \times$ or higher.^{54–56,59–68,70,73}

Some studies reported that patients presented specimens to the health care provider as evidence – fibers, lint, hair and skin scrapings, etc – and this was interpreted as being diagnostic of DI.^{55,59–62,64,66,70,71} In many of these case studies, there was no mention of any analysis of patient-supplied specimens to determine composition.^{54,59,60} In a few cases, the health care provider did nothing more than a gross visual identification of patient-provided specimens.^{55,62,66,70,71} Some studies did not mention fibers associated with their cases at all.^{55,58,60} Only seven of these studies indicated that the subjects had heard of MD.^{54,56,58,61–63,70}

In some case studies, a patient was diagnosed with DP or DI on very little evidence. Bhandary et al diagnosed DP in patients who felt crawling sensations and thus thought they had bugs in their ears or nose.⁵⁵ Such conditions as

seborrheic dermatitis or eczema can cause formication and crawling sensations inside the ears and nose, and should be ruled out before diagnosing mental illness. Sandhu and Steele diagnosed a patient with DI because the patient felt as though she had fibers growing into her eye. The patient had ectropion, and perhaps this was a factor contributing to the uncomfortable sensations.⁷³ In these cases, underlying causes for sensations were not thoroughly investigated before assuming the patient was having sensory hallucinations. Furthermore, given the sensations of formication, the beliefs in bugs in the first cases and of fibers in the second case are not unreasonable or inappropriate.

In cases where a health care professional did not look for filaments, it is unclear whether or not patients with MD were in these studies. Some studies did not mention if the patient had lesions.⁵⁴ Some reports mentioned lesions or skin abnormalities, but did not describe examination with magnification of $50\times$ or higher for fibers in or projecting from skin.^{56,58–60,62–67,70,73} Other studies mentioned that the skin was completely normal and that no skin abnormalities were present; therefore, it is very unlikely that patients in these studies actually had MD, as they did not have the diagnostic clinical finding.^{55,61,65,71,75}

There are only three case studies that specifically mention the presence of fibers either projecting from or embedded in skin.^{57,72,75} Roncati et al⁷² reported "gravish spots" under skin, then used scanning electron microscopy (SEM) and energydispersive spectroscopy (EDS) to study the spots. SEM showed that the spots were associated with fibers described as "synthetic wire" consistent with samples from a washing machine, as well as keratin fibers consistent with hair from the patient's dog. The EDS analysis detected carbon, sulfur, and oxygen peaks - elements for keratin - but EDS could not reveal what type of keratin it was. Therefore, the "synthetic wire" could have been keratin filaments from the patient. The authors concluded that the keratin hairs were of canine origin, based on morphological resemblance to the patient's dog hair, yet they provided no further proof of this conclusion. As some MD fibers are small hairs, determining whether the hairs are human or canine in origin is important. SEM shows only the outer shape of a specimen, so the scaling pattern is the only morphological feature available for comparison, and the imbricate scaling of canine and human hair is guite similar (TA Evans, TRI Princeton, personal communication, September 13, 2017). EDS analysis can only tell the chemical composition of the specimen and again, human and canine hair would be similar.77

Ohn et al saw only one black fiber protruding from the skin, and then claimed that this single fiber was lost during

Ohn of al75			on skin		snirochetes	
					apii ociicco	
	30-year-old	Fibers under skin, stinging in fingers	One fiber on	Lost during processing	Yes, but different methods	Not reported
	female		dermal side of		in abstract and text	
			biopsy		indicated negative results	
Ranka et al ⁷¹	50-year-old	Fibers coming out of skin	Not reported	Patient supplied specimen,	Not reported	Not reported
	female)		visual identification		
Roncati et al ^{72}	49-year-old	Fibers coming out of skin	Yes, gray spots	Yes, used SEM/EDS,	Yes, used serology, but	HCV infection, "myoclonies" [sic]
	female	I	containing fibers	methods not sufficient	did not indicate if positive	
				to determine source of	or negative, methodology	
				keratin fibers	insufficient	
Sandhu and	65-year-old	Sensations of fibers in eyelid, "wormy	Not reported	Not reported	Not reported	Ectropion
Steele ⁷³	female	things" coming from skin, self diagnosed with MD				
Mortillaro et al ⁷⁰	37-year-old	"Black substance" coming out of hands	Not reported	Not reported	Not reported	Amphetamine and buprenorphine use
	female					
Fellner ⁶⁷	44-year-old	Crawling sensations, strings and	Not reported	Not reported	Not reported	History of cocaine and heroin use,
Case I	female	parasites coming out of eyelids,				seborrheic dermatitis
		eyelashes, and ears				
Fellner ⁶⁷	90-year-old	Worms and strings coming out of body	Not reported	Not reported	Not reported	Senile dementia, Trichuris infection
Case 2	female					
Altunay et al ⁶⁶	65-year-old	Pruritis, stinging on head, paper and	Not reported	Looked at patient-supplied	Not reported	Vitamin B ₁₂ deficiency, cranial trauma
Case I	female	wood emerging from skin		specimen		confirmed by MRI, hypertension
Altunay et al ⁶⁶	71-year-old	Pruritis, sand-like material out of skin,	Not reported	Indicated specimens were	Not reported	Vitamin B ₁₂ deficiency, psychosis not
Case 2	female	belief of infection		presented, but did not		otherwise specified
				indicate if they looked at		
				them		
Altunay et al ⁶⁶	53-year-old	Burning sensations, worms coming out	Not reported	Not reported	Not reported	Vitamin B ₁₂ deficiency,
Case 3	female	of skin				hypercholesterolemia, hyperglycemia,
						hypothyroidism, cultural beliefs may have
	-		-			been a factor
Altunay et al [®]	27-year-old	Bugs crawling under scalp and hair loss	Not reported	Not reported	Not reported	Vitamin B ₁₂ deficiency, schizoaffective
Case 4	female					disorder
Altunay et al ⁶⁶	65-year-old	Pruritus and bugs on head	Not reported	Looked at dandruff flakes	Not reported	Brief psychotic disorder, vitamin B ₁₂
Case 5	female			for lice		deficiency
Altunay et al ⁶⁶	65-year-old	Pruritus and crawling sensations,	Not reported	Not reported	Not reported	Schizophrenia
Case 6	female	believed a snake migrated in her body				
Dewan et al ⁶²	68-year-old	Cutaneous erosions and hair loss,	Not reported	Patient brought specimen,	Not reported	Reactive depression
Case I	female	thought a Mahonia bush was inside her		described as normal,		
				methodology not specified		
Dewan et al ⁶²	63-year-old	Fibers in scalp, eyebrows, and ears	Not reported		Not reported	Previous infestation with lice, used LSD
Case 2	male					and other hallucinogens

Study						
	Case	Complaint	Fibers present on skin	Fibers studied	Detection of spirochetes	Underlying conditions
Grosskopf et al ⁶⁴	39-year-old woman	Insect and hair emerging from maxillary gingiva	Not reported	Patient supplied samples from feet, visually identified	Not reported	Bipolar disorder, admitted rubbing gingiva with cloth
DeBonis and Pierre ⁶¹	46-year-old male	Pursued by Japanese mafia, crawling sensations, cocoons emerging from	Not reported	Not reported	Not reported	Used cannabinoids, ivermectin toxicity
Robles et al ⁴³ Case I	60-year-old male	body, seit-diagnosed with MU Reported hard hair bulbs, and that cartilage and fibrous material emerged	Not reported	Not reported	Not reported	Secondary bacterial infection, treated successfully with doxycycline
Robles et al ⁴³ Case 2	35-year-old female	rrom skin Reported black fibers in skin, denied parasites or organisms	Not reported	Not reported	Not reported	Secondary bacterial infection, treated successfully with doxycycline
Robles et al ⁴³ Case 3	50-year-old female	Reported rocks and fibrous threads in skin	Not reported	Not reported	Not reported	Not reported
Freudenreich et al ⁵⁸	43-year-old male	Believed he had parasites, self- diagnosed with MD	Not reported	Not reported	Not reported	HIV infection
Reid and Lio ⁶⁰	47-year-old female	Painful lesions with thread-like fibers	Not reported	Brought in bloody specimens on paper towels, did not indicate they were studied	Not reported	Sepsis, diabetes, restless-leg syndrome, fibromyalgia
Dovig ¹⁵⁷	61-year-old female	Reported fibers coming out of oral lesion	Yes, three fibers removed	SEM showed little microstructure and homogeneous cross section; spectrum profile showed primarily carbon and small amount of oxygen, consistent	Not reported	Hyperthyroidism, osteoporosis, history of mononucleosis and hepatitis
Harth et al ⁵⁹	55-year-old female	Fibers and barbs in skin, fatigue, cognitive dysfunction, night sweats, sinus pressure	Not reported	way synatecut noe Brought in skin specimens, did not indicate they were studied	Not reported	Not reported
Vila-Rodriguez and Macewan ⁵⁶	57-year-old male	Erythematous lesions, self-diagnosed with MD	Not reported	Not reported	Not reported	Not reported
Bhandary et al ⁵⁵ Case I	23-year-old female	Reported a bug in ear	Not reported	Not reported	Not reported	Not reported
Bhandary et al ⁵⁵ Case 2	70-year-old male	Complained of a bug in ear	Not reported	Not reported	Not reported	Not reported
Bhandary et al ^{ss} Case 3	58-year-old male	Complained of a bug emerging from nose, crawling and itching sensations on nose	Not reported	Not reported	Not reported	Not reported
Murase et al ⁵⁴	45-year-old female	Murase et a ^{ls4} 45-year-old Self-diagnosed with MD Not reported Not reported Female	Not reported	Not reported	Not reported	Not reported

Dovepress

Dovepress

processing for histological examination.⁷⁵ Therefore, one cannot draw any conclusions about the composition or origin of this fiber. Dovigi provided convincing evidence that the fibers extracted from an oral lesion on the mucosal distal tuberosity of a tooth were synthetic carbon-based fibers, but there is no evidence that the fibers were self-implanted.⁵⁷ Dental floss is composed of synthetic fibers, such as nylon.⁷⁸ Fibers could have been introduced during flossing, especially if the floss had frayed and become lodged between teeth, eventually festering and causing a lesion. Belief that the fibers had originated in the tissue would be reasonable under those circumstances.

The case studies varied in terms of looking for pathogens, but on further examination all of the studies fall short in looking for spirochetal infection. Only two of the case studies looked for Borrelia infection, and neither of these performed a thorough laboratory analysis to search for spirochetes.72,75 The description of testing for Borrelia in these studies is not sufficiently detailed to know what was actually done. In science, reproducibility is important, and methodologies should provide enough details that others can repeat them. Roncati et al stated: "In adjunct, the patient had noticed an increase in the viscosity of mucus, saliva, and tears, as to produce four unexplainable corneal ulcers in the last two years, without a rise in the autoimmunity or Borrelia spp. serology".⁷² There is no mention of whether or not the Borrelia spp. serology was interpreted as being positive or negative, what species or type of Borrelia antigens were used, what laboratory the serology was performed at, or what method was used to detect the antibodies. Furthermore, although the patient had a few gray spots containing fibers, there was no evidence they were self-implanted or related to a delusional belief. Therefore, the study cannot disprove an infectious etiology for MD.

The study by Ohn et al is no better in terms of providing methodology.⁷⁵ In fact, the methodology in the abstract does not match the text. While the abstract states that polymerase chain reaction (PCR) testing for Bb was negative in serum, the text states that Bb serology was negative. It is thus unclear whether serology or PCR testing was used to diagnose Bb.⁷⁵ There is mention that a Warthin–Starry stain was performed, and histological examination revealed only a mild lymphocytic infiltration. However, because Bb is pleomorphic, such stains can be difficult to interpret, and mild lymphocytic infiltration is precisely what one would expect in Bb skin lesions, such as erythema migrans (EM) rash sites.⁷⁹ Studies that do mention the search for and identification of pathogens other than *Borrelia* spp. are sadly lacking. The methodology in the study by Altunay et al mentioned "laboratory investigations

including routine biochemical analyses of the blood and urine, cutaneous biopsy, the microscobic [sic] analysis of so-called parasites or materials emerging from the skin".⁶⁶ DeBonis and Pierre described their microbiological methodology as "Evaluation by a primary care physician revealed no signs of infection".⁶¹

Many studies included cases that did not meet the DSM-V criterion for delusional disorder. Some studies featured patients who were clearly delusional and had or likely had serious underlying psychiatric illnesses, such as schizophrenia.^{62,66} Some described conditions that clearly indicated the patient had disease affecting the central nervous system: Roncati et al indicated the patient in their case study had "myoclonies" [sic], which presumably means seizures or muscle twitches; one patient in the study by Fellner et al had senile dementia; and the patient in the report of Freudenreich et al had HIV infection. 58,67,72 Some studies included cases where so-called delusional disorders could have had cultural influences.55,66 Some studies mentioned underlying medical conditions that may have caused psychiatric disturbance. In the study by Altunay et al, five patients had vitamin B_{12} deficiency and one had thyroid disease in addition to vitamin B₁₂ deficiency.⁶⁶ In the study by Reid and Lio, one patient had diabetes mellitus.⁶⁰ Patients in other studies were using psychoactive drugs.^{56,61,62,67,70} The patient in the case study by Roncati et al had hepatitis C virus infection.72

A few case studies claimed that treatment with antipsychotic medication was curative.^{55,59,60,66} In contrast, many more case studies indicated that treatment with antipsychotic drugs reduced symptoms but was not curative55,58,61,66,70,71 or that antipsychotics were ineffective.^{62,63,65} In fact, Robles et al suggested that treatment with antibiotics was more successful than treatment with antipsychotics, although they too concluded that MD was delusional rather than infectious. They reported that treatment of two patients with doxycycline and no antipsychotics resulted in complete resolution of the condition, while one subject treated with antipsychotics and no antibiotics did not have disease resolution.65 Some studies indicated that antipsychotic drugs were prescribed, but failed to report if treatment was effective, 54,55,64,75 and Roncati et al failed to report what (if any) treatment was prescribed.⁷² Some of the studies reporting cure or benefit with antipsychotic drugs used other treatment methods in addition to the antipsychotic medication, and without controls one cannot be sure which variable was responsible for the patient's improvement.55,62,66,67,73

There were only five reports of studies involving larger cohorts of patients.^{33,68,69,74,76} Four of these were retrospective

studies,^{68,69,74,76} and the remaining study selected its cohort by conducting a retrospective search through medical records.³³ Retrospective studies are limited, because data may be incomplete and cases may lack laboratory analysis or proper documentation. The retrospective study by Mohandas et al74 included 35 patients and made no mention of the presence of fibers. The study reported female predominance, with a mean age of 54.6 years. Psychiatric comorbidities (anxiety and depression) were noted in 68.5%, and management of patients included treatment with psychotropic medications combined with topical and oral antibiotics. Improvement was reported in less than half of the cohort (40%), and all four patients who received low-dose oral antibiotic therapy noted improvement.⁷⁴ The study by Hylwa et al from the Mayo Clinic was a retrospective study of psychiatric comorbidity in a cohort of 54 patients diagnosed with DI. Comorbidities were found in 74% of these patients, and there was no mention of fiber or pathogen detection in the retrospective report.69

Foster et al also conducted a retrospective study of DI at the Mayo Clinic.68 Medical records of 147 patients were reviewed to determine demographic information, historical and physical findings, and treatment. In this cohort, 81% had a history of one or more psychiatric illnesses (the most common diagnosis being depression), 11% had a history of drug use (methamphetamines, cocaine, heroin, marijuana, and other street drugs) that may have contributed to their symptoms, and only 20% of subjects reported having fibers in their skin, and thus the cohort was composed predominantly of non-MD subjects. The study lacked fiber analysis, and there was no mention that any skin-associated fibers had been visualized by the investigators, so it is possible that there were no subjects in the study meeting the key diagnostic MD criterion. Methodology for detecting any pathogens was lacking, and there was no mention of detection of Borrelia or other tick-borne pathogens at all. Nevertheless, the authors stated that they did not find evidence of infestation in patient-provided specimens, biopsies, or tests for ova and parasites.68

The CDC–Kaiser Permanente Northern California– Armed Forces Institute of Pathology collaborative study (CDC study) selected their cohort via a retrospective search through medical records.³³ This study had significant flaws. The case definition did not require the presence of fibers embedded in or projecting from skin; therefore, selection was on the basis of self-reported cases, and resulted in a heterogeneous group of subjects. Eligibility to participate in the study was limited to those enrolled in a Kaiser Permanente plan. The number of participants diminished as the study progressed: whereas 467 subjects were identified by a search of Kaiser Permanente electronic records, cultures for pathogens were conducted on only 28 subjects, and fibers were collected from only 12 subjects.³³ Fiber analysis was performed and cotton-textile fibers identified, but the authors admitted they did not find fibers that were embedded or projecting from skin, and they admitted that they may have introduced cotton fibers at the time of sampling. Two of the subjects identified in the electronic search died, and the cause of death was not disclosed.

Objective findings of illness that could have accounted for the symptoms were ignored: cognitive impairment, somatic complaints, neuropsychiatric symptoms, multiorgan symptoms, and the presence of inflammatory markers.^{33,80} Cases with these findings do not meet the DSM-V criteria for delusional disorder. Most importantly, although the authors acknowledged that the literature had suggested an association between MD and LD, they did not perform any specific detection methods, such as *Borrelia* culture or immunohistochemical staining, for any *Borrelia* spp., and the search for LD was limited to insensitive serologic testing. In conclusion, they used a flawed case definition, selected the wrong cohort, selected the wrong specimens, performed the wrong tests, and came to incorrect conclusions with respect to MD and the association with LD.^{33,80}

Evidence of an infectious etiology Early history

In modern times, spirochetal infection was implicated as an etiologic factor for MD as early as 2006, when William Harvey, a former medical director of a laboratory contracted to work for NASA, explained to a medical reporter, Chico Harlan with the *Pittsburgh Post-Gazette*, that he had been studying a group of 70 MD patients, all of whom were infected with Bb, the causative agent of LD.³² Savely et al in 2006 reported that the principal author, nurse practitioner Virginia Savely, had seen 80 patients in her practice who fit the criteria for MD, and all but one of these patients had tested positive for LD.²

A subsequent study by Harvey et al attempted to delineate MD characteristics in a cohort of 25 self-diagnosed MD patients.⁸¹ Although these patients apparently met the case definition for DP, the authors felt the cause and effect of the symptoms were reversed from those of DP, and they suggested that an infectious process was responsible for the development of symptoms. They reported that the male:female ratio was approximately equal, that 23 of 25 subjects had prior psychiatric diagnoses, around 50% had

sensations of movement, 70% had excoriations or lesions, and that fibers were present in about a third of patients.⁸¹ Central nervous system symptoms, cardiac symptoms, endocrine dysfunction (hyperparathyroidism, adrenocortical hypofunction, Hashimoto's thyroiditis, hypercalcemia, elevated fasting insulin levels, and parathyroid adenomas), a high rate of autoimmune disease, and low core body temperature were commonly encountered in their cohort. Laboratory evidence of abnormalities that were commonly encountered included anemia, leukopenia, high monocyte count, low natural-killer cells, elevated serum calcium, elevated globulin levels, and elevated inflammatory markers (CRP, TNF α , IFN γ). Skin abnormalities included excoriations, angiomas, and filament/ granule production. The need for a credible MD case definition was emphasized.⁸¹

Savely and Stricker analyzed clinical findings in a cohort of 122 subjects with documented presence of unusual filaments projecting from or embedded in skin.⁴ The key objective of this study was to develop a credible case definition for MD, and because cutaneous fibers were the unique objective finding, the presence of such fibers was determined to be an obligatory part of the case definition. The link between MD and LD was explored, and the study reported that 96.8% of subjects had either positive LD tests by Western blot or clinical diagnoses of LD; many had positive tests for coinfecting tick-borne illnesses, and the demographics of the LD patients and MD patients in their practices proved to be similar. Other important findings in the cohort group were female predominance and hypothyroidism.⁴

Middelveen and Stricker provided evidence of spirochetal involvement in the evolution of MD.⁶ MD was compared to bovine digital dermatitis (BDD), a disease in cattle caused by various species of treponemes. Several similarities between MD and BDD were noted, including unusual filament formation, female predominance, rapid spread, exposure to unsanitary conditions or humid environments, and positive response to antibiotics. The fact that spirochetes caused unusual filament formation in cattle suggested that a similar mechanism might occur in MD patients. The fact that spirochetes were visible in BDD histological sections suggested that spirochetes might be present in MD tissue as well.⁶

Fiber analysis

Histological studies have shown that filaments in MD tissue are not textile fibers, but are biofilaments produced by human epithelial cells and stemming from deeper epidermal layers, upper dermal layers, and the root sheath of hair follicles (Figure 1).^{7,82,83} MD cutaneous filaments are predominantly composed of keratin and collagen, as determined by histological studies, and appear to be produced by activated keratinocytes and fibroblasts.^{82,83} The base of filament attachment to epithelial cells demonstrates nucleation that is continuous with that of surrounding epithelial cells, indicating that the filaments are of human cellular origin (Figure 2).⁸³ Histochemical staining of skin sections containing embedded filaments with Congo red resulted in apple-green birefringence suggestive of an amyloid component, although this remains to be confirmed using more specific methodologies.⁷ Calcofluor-white staining of skin sections with embedded filaments was negative, and thus MD filaments do not have any cellulose content from plant fibers, such as cotton, or chitin from fungal cells or insect exoskeletons.⁷

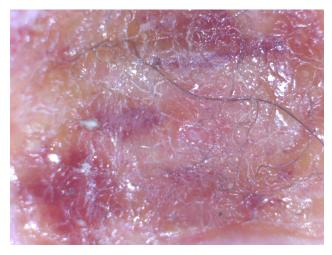

Figure 1 Embedded cutaneous blue and white filaments. Notes: Note elaborate arrangement with branching and tapered ends; magnification 50×.

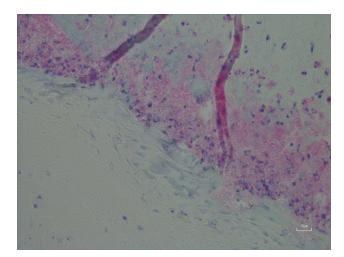

Figure 2 Longitudinal sections of filaments originating in the basal layer of the epidermis adjacent to the dermis; magnification $400 \times$.

Several independent studies have shown that blue MD fibers were human hairs or hairlike extrusions and that blue coloration resulted from melanin pigmentation (Figure 3). Blue textile fibers are colored by dyes, not by blue melanin pigmentation; therefore, it is not possible that blue MD fibers are textile in origin. MD filaments are hairlike extrusions, and some MD fibers are very fine human hairs.^{7,82,83} The coloration of blue fibers was shown to result from melanin pigmentation, which was demonstrated by positive histochemical staining with Fontana Masson. A confirmatory study performed at a laboratory specializing in biofibers and coloration established that embedded blue fibers in MD dermatological specimens were human hairs.

SEM of blue MD fibers shows cuticular scaling consistent with human hairs, and transmission electron microscopy shows darkly stained, disorganized melanosomes consistent with human hairs.^{7,83} Microspectrophotometry reflectance of blue fibers is consistent with that of pigmented tissues, and Raman spectroscopy results in relevant peaks corresponding to carbamate compounds and melanin aromatic rings (MD Shawkey, University of Akron, personal communication, 2013).⁷ An investigation concluded that fibers were not selfimplanted, due to the fact that they were deeply embedded in skin in a manner that a patient would not be able to achieve (MD Shawkey, University of Akron, personal communication, 2013).

Other MD findings

If MD specimens are examined, they demonstrate evidence of abnormal keratin and collagen expression. In addition to the formation of abnormal cutaneous fibers, many patients

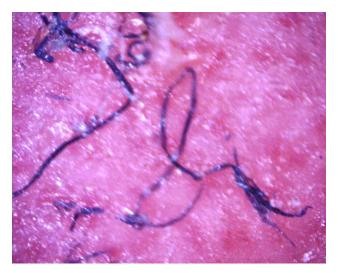

Figure 3 Filaments remaining embedded in deeper layers of skin after removal of a callus; magnification $100 \times$.

report changes to hair and fingernails.⁸² Deformed follicular bulbs, pili multigemini (formation of multiple hair shafts within individual follicles), filamentous projections from the follicular sheath surrounding hair bulbs, and the formation of thickened keratin projections are common findings.^{82,83} The authors of this paper have had the opportunity to examine many MD lesions and MD dermatological specimens (Fesler, Middelveen, and Stricker, unpublished data, 2017). We have noted that MD lesions can begin as folliculitis that evolves into ulcerative filamentous lesions, with further evidence of keratin and collagen abnormalities, such as formation of keratin projections, formation of hardened comedo-like masses, and deformities of hairs and hair follicles, as mentioned previously.

Keratin projections are thickened follicular casts. When sectioned and stained with Gömöri trichrome, these follicular casts are abnormal in that although the outer surface is composed of keratin-rich tissue, the interior can contain collagen-rich tissue. Comedo-like masses can emerge from pores spontaneously or when scratched, and are sometimes described by patients as being sand-like. Patients may misinterpret these objects as being seeds, eggs, cocoons, parasites, or even arthropods. These comedo-like masses can contain embedded keratin or collagen filaments and/or projecting filaments. When they form inside a pore or follicle, they may form a tight wad of fibers (Figure 4A). Hair and follicular bulb deformities include pili multigemini (mentioned previously) (Figure 4B), hairs or fibers growing downward deep into the dermis rather than in the opposite direction through the pore opening, and follicular sheaths with filamentous projections. These projections can completely cover the follicular sheath, and may be interpreted as caterpillars by patients.

Contaminating extraneous artifacts can complicate identification of legitimate dermatological findings in MD. We have found pollen, noninfesting arthropods, feathers, and mites in patient-supplied specimens. Some patients have described the production of "fuzzballs". We performed histological sectioning and staining with Gömöri trichrome on such artifacts and determined the "fuzzballs" in patientsupplied samples that we studied were largely composed of textile fibers, but did have some keratin fibers or keratinized tissue present as well. We speculate that such artifacts may include keratin-containing material related to MD, but that textile fibers can attach to sticky exudate or can tangle into filamentous lesions. Other patients have described hexagonal crystals and "glitter" in MD skin. Spectroscopic analysis of the hexagonal crystals proved that they were contaminating man-made hexagonal objects (of the type used in cosmetics

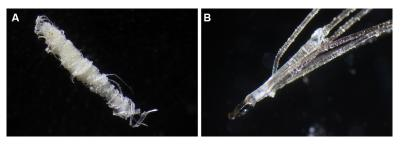

Figure 4 (A) A filamentous follicular cast. White filaments originating on the outer follicular sheath are growing in a coiled manner. Magnification $50 \times$. (B) Pili multigemini, a common finding in Morgellons disease patients, with multiple hairs forming from a single bulb. Magnification $50 \times$.

and greeting cards) with either cellulose or plastic centers and a metallic coating (V Loyd, Mount Allison University, personal communication, 2017). The "glitter" that we studied contained salts that were likely human bioproducts, and may have a role in MD (unpublished data). As extraneous artifacts can contaminate sticky lesions, it is important to collect only fibers deeply embedded in skin or clearly projecting in a hair-like manner for studies intended to determine fiber composition.

As mentioned earlier in the report, cattle with BDD form lesions that produce unusual keratin projections. Although visually different from the small slender filaments in MD lesions, we have also observed slender fibers in BDD specimens that strongly resemble the fibers in human MD (Figure 5) (unpublished observation).

Detection of pathogens

Early on in MD history, a link between MD and LD was reported.^{1–7} Savely and Stricker reported that 96.8% of their cohort of 122 MD patients had either positive LD serology or an LD diagnosis.⁴ A more recent study reported that 6% of LD patients in a cohort of Australian LD subjects had MD,⁸⁴ and *Borrelia* spirochetes have repeatedly been detected in skin and bodily fluid specimens from MD subjects. Preliminary studies reported that Bb sensu stricto (Bbss) spirochetes were detected in dermatological tissue removed from MD lesions of four North American patients,^{83,85} and an ensuing study reported the detection of *Borrelia garinii* in MD samples from an Australian patient.⁸⁶

A larger study was needed to verify the association between *Borrelia* infection and MD. Consequently, a study of 25 North American MD patients confirmed the presence of *Borrelia* spirochetes in MD-tissue and body-fluid specimens, both directly in dermatological specimens and in cultures obtained from MD patients using microscopic, histopathological, and molecular detection methods.⁸⁷ This study provided evidence for the presence of *Borrelia* DNA in MD specimens by PCR followed by DNA sequencing performed by two independent laboratories. PCR technology amplified *Borrelia* DNA in 13 MD whole-callus specimens (nine sequenced), four cultures inoculated with dermatological tissue (one sequenced), eight blood cultures (two sequenced), two vaginal secretion cultures (both sequenced), and one intestinal specimen. The *Borrelia* spirochetes detected in these studies were identified primarily as Bbss, but *B. garinii* and *B. miyamotoi* were also reported.⁸⁷

The fact that motile spirochetes identified as Borrelia spp. were detected in Barbour-Stoenner-Kelly H medium inoculated with MD dermatological tissue proves that spirochetes present in MD tissue are viable.85,87 Identification of Borrelia spirochetes in cultures is complicated by fastidious growth requirements and pleomorphism,^{88,89} but PCR amplification of cultured spirochetes in these studies provided confirmatory molecular identification of live Borrelia spirochetes in specimens from MD subjects.⁸⁷ Four laboratories independently confirmed the presence of Borrelia DNA in MD specimens using PCR technology and confirmatory DNA sequencing.7 Recently, independent researchers from Canada using PCR technology and confirmatory DNA sequencing have detected Borrelia DNA in cultures inoculated with specimens from MD patients (J Lewis, V Lloyd, Mount Allison University, personal communication, 2017). Therefore, five laboratories using PCR technology have now provided confirmation of Borrelia DNA in MD specimens, including four species of Borrelia: Bbss, B. garinii, B. hermsii, and B. mivamotoi^{7,90,91}(J Lewis, V Lloyd, Mount Allison University, personal communication, 2017). The detection of Borrelia spirochetes is reproducible, providing that correct methods of detection are employed (Figure 6).

Borrelia spirochetes can invade and replicate inside fibroblasts and keratinocytes,^{92–94} and have been isolated in vitro from monolayers of keratinocytes and fibroblasts despite antibiotic treatment.^{92,93} Sequestration in these cells may be a contributing factor in the development of refractory infection

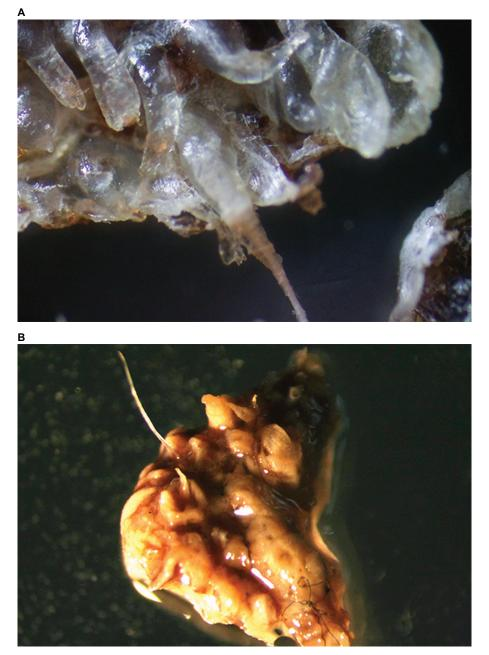

Figure 5 (A) Thickened keratinized follicular casts in a Morgellons disease specimen that grew inward into the dermis. Note the clear inward-growing hair. Magnification $100 \times$. (B) Specimen from a bovine digital dermatitis lesion with similarities to human Morgellons specimens. Note thickened keratin projections and the threadlike blue filament (lower part of specimen). Magnification $50 \times$.

in MD patients. In support of that hypothesis, *Borrelia* spirochetes were detected in MD skin specimens removed from patients treated with aggressive antibiotic therapy.⁸⁷ Hypothetically, intracellular infection of keratinocytes and fibroblasts would be able to alter keratin and collagen gene expression, respectively, resulting in unusual filament formation.⁷ Some patients report that gel was secreted from their skin. We sectioned these dried-gel secretions, and immunostaining targeted to *Borrelia* was positive and demonstrated a

copious quantity of well-formed spirochetes embedded in a clear matrix. This finding is consistent with biofilm formation (unpublished data). The spirochetal load in MD specimens is high and suggests biofilm formation in vivo.^{85,87} The formation of biofilms may also contribute to the severity of the dermopathy and antibiotic resistance.

The key etiologic factor contributing to the evolution of MD lesions seems to be infection with *Borrelia* spp., the pathogen most consistently detected in MD patients.

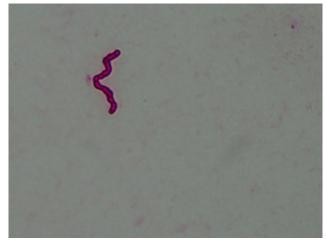

Figure 6 Single spirochete from a Morgellons disease skin specimen immunostained for detection of *Borrelia*. Magnification 1,000×.

However, we speculate that the etiology of MD is multifactorial. Factors such as genetic predisposition, endocrine influences, immune status, and the presence of other infections, particularly tick-borne coinfections, appear to play a role in the development of this phenomenon.^{1–7} Pathogens other than *Borrelia* spp. have been detected in MD tissue samples, including *Helicobacter pylori*, *Treponema denticola*, and *Bartonella henselae*.^{87,90,91,95} Preliminary genetic studies have demonstrated nine genes with significant sequence variation in MD patients (E Sapi, University of New Haven, unpublished observation, 2017). Examination of genetic factors that contribute to MD is currently in progress.

Recently, MD-like filamentous dermatitis was described in domestic dogs, and Bbss was detected by PCR amplification confirmed by DNA sequencing, thus providing evidence that MD-like filamentous dermatitis may be associated with LD in these dogs.⁹⁶ Interestingly, many of these dogs were bulldogs or other breeds with color-dilution genes, thus suggesting that genetics may predispose certain breeds of dogs infected with *Borrelia* to develop this skin condition. Many of the owners of these pets had no prior knowledge of MD, and thus these were not cases of delusion by proxy.⁹⁶ The fact that a condition analogous to MD in humans can occur in dogs and a similar animal model of spirochetal infection associated with filament formation – BDD – occurs in cattle provides supportive evidence that MD is an infectious process.

Antibiotic treatment of MD

Although there is anecdotal evidence that MD responds to antibiotics,^{1–7} controlled studies of MD treatment with antibiotics have not been conducted. Optimal treatment for MD remains undetermined. Two of the authors report success in treating LD/MD patients with antibiotics. In general, early treatment contributes to a better patient outcome. Treatment aimed at the underlying tick-borne disease is essential to resolve MD dermopathy, and treatment may require both prolonged combination-antibiotic therapy and the identification and treatment of any coinfecting tick-borne diseases or other exacerbating factors. Some patients benefit from antiparasitic therapy, although there appears to be no direct evidence of parasite infection in MD.

Clinical classification of MD

A clinical classification scheme has been proposed for MD:

- early localized: lesions/fibers present for less than 3 months and localized to one area of the body (head, trunk, extremities)
- early disseminated: lesions/fibers present for less than
 months and involving more than one area of the body (head, trunk, extremities)
- late localized: lesions/fibers present for more than 6 months and localized to one area of the body (head, trunk, extremities)
- 4. late disseminated: lesions/fibers present for more than 6 months and involving more than one area of the body (head, trunk, extremities).

This classification scheme centers on the duration and location of MD lesions with the intent to validate and standardize the diagnosis of MD.^{7,87}

Discussion

The diagnosis of Delusional disorder 297.1 (F22), somatic type, as described in the DSM-V, requires clinical judgment, as the delusional belief should not be better explained by another mental disorder, be caused by the effects of a substance or medication, nor caused by other medical conditions, such as infection. Many of the case studies cited in this paper mentioning MD concern patients who have medical conditions such as diabetes, vitamin B_{12} deficiency, substance-abuse problems, and infections that could be implicated in the development of their symptoms, and diagnosing such patients with delusional disorder is contrary to DSM-V principles. The diagnosis of a delusional disorder is best made by a professional with mental health training, such as a psychiatrist. Single, isolated delusions are quite rare, and truly delusional patients have evidence of other delusions, not just DOP.

There is significant overlap in the array of symptoms that may accompany LD, MD, and mental illness, thus complicating the diagnosis. In theory, patients who do not

have MD but who are delusional could think they have MD if they have had exposure to the topic through the Internet or other means.^{7,87} To complicate the diagnosis further, MD patients may exhibit neuropsychiatric symptoms, and many have psychiatric diagnoses, such as bipolar disorder, attention-deficit disorder, obsessive compulsive disorder, and schizophrenia.^{1,7,81} Therefore, many MD patients may have psychiatric comorbidities, and in some cases, patients have been misdiagnosed with a psychiatric illness that they do not have.⁷ Some MD patients may have false beliefs that are not delusional in origin. Lack of scientific knowledge can cause patients to misinterpret symptoms, such as the presence of filaments and sensations of formication as worms, arthropods, or other infestations. In addition, MD lesions are sticky and arthropods or artifacts can adhere to exudate, and patients may incorrectly believe these external factors are associated with the dermopathy.^{7,87}

A patient who (because of symptom misinterpretation or lack of scientific knowledge) believes he or she has a parasitic infestation should not be diagnosed with delusional mental illness. It is logical for a patient to speculate that a complex of symptoms, including abnormal skin fibers coupled with formication, could be caused by a parasite. Furthermore, patients with MD are not always aware that they have filaments, because magnification is needed to visualize the filaments and many are diagnosed with other conditions, such as lichen sclerosus or prurigo nodularis, which lack filament formation.^{7,87} In addition, systemic LD is commonly associated with dermatological conditions and neurological symptoms, such as paresthesias.7,87,97,98 As such, multiorgan MD symptoms overlap with LD because MD is associated with LD, and this dermatological and neurological symptom overlap may partly explain the odd movement or stinging sensations that MD patients experience.

The DSM-V does not mention DOP, DI, or DP. In the case of Delusional disorder 297.1 (F22), delusions are not the beliefs themselves, but the way they are interpreted by patients. Delusions are profound, intensely held beliefs that seem barely swayed by evidence to the contrary, even to the point of believing in the bizarre.^{34–36} In contrast, the presence of human biofibers embedded in skin of MD patients is factual: the patients are not hallucinating imaginary fibers, and they are not implanting textile fibers or hallucinating an imaginary infestation. MD is not a case of fixed belief despite lack of medical evidence, because if fibers are present and they are visible under magnification, then there is medical evidence. MD fibers projecting from and embedded in skin may have elaborate configurations with branching, and the

filaments may have tapered ends. Even skilled microsurgeons could not implant the fibers in that configuration.

The evidence is present in patients who have MD, but in order to be recognized, a physician must be willing to look. If patients meet the case definition for MD with visible skin fibers and do not believe they are infested, these patients do not meet the criteria for a diagnosis of Delusional disorder 297.1, somatic type, as described in the DSM-V. Creeping and crawling sensations unaccompanied by delusions of infestation are not enough to give a patient a diagnosis of delusional disorder. These sensations are consistent with the well-recognized symptom of formication that occurs with peripheral neuropathy and is associated with many medical conditions, such as diabetes, chronic infections, menopause, skin cancer, and multiple sclerosis, and exposure to various chemical substances, such as toxins, certain medications, alcohol, or recreational drugs. It is contrary to proper psychiatric diagnosis to label a patient as having a delusional mental illness based solely on a complaint of formication.

LD and associated tick-borne diseases may be accompanied by mental illness.99-101 Chronic progressive neurodegenerative diseases can be caused by infection and resulting prolonged inflammation.^{101,102} The spectrum of mental illnesses associated with LD varies in severity, and includes anxiety, depression, paranoia, schizophrenia, bipolar disorder, sensory hallucinations, and homicidal tendencies.^{101,103} Some of these neuropsychiatric conditions involve a delusional component. Delusions resulting from infectious processes do not meet the DSM-V criteria for delusional disorder. Furthermore, the presence of psychiatric comorbidities is not proof that a patient is delusional. Some patients have a component of posttraumatic stress disorder and are hypervigilant and overreactive to physical symptoms, rather than being delusional. If a health care provider cannot tell the difference between a hypervigilant patient and a delusional patient, the provider is not qualified to diagnose delusional disorder.

The presentation of specimens or pictorial evidence to a doctor is not an indication of delusional disorder or mental illness. This action was never included as an indication of delusional disorder in the DSM-V. Likewise, the fact that a patient with beliefs of infestation accompanied by movement sensation has psychiatric comorbidities^{69,74} is not proof of delusional disorder and is contrary to the recommended practices of the DSM-V.⁸⁰ In most of the case studies that equate MD with DOP, DP, or DI, patient-supplied evidence was dismissed, evidence of disease (physical and laboratory) was dismissed, fibers were identified as being textile

in origin based solely on visual examination, physicians were unwilling to examine skin at sufficient magnification to see microscopic fibers, and all too quickly patients were diagnosed as being delusional in a manner that is contrary to the DSM-V approach to psychiatric diagnosis.

The bar set for burden of proof is higher for those proposing an infectious etiology than for those proposing that MD is delusional. Many of the papers reviewed in this analysis relied solely on visual identification for "textile fibers". Others did not select the correct patients to study (ie, patients with documented embedded or projecting cutaneous filaments) or did not collect the correct specimens, collecting instead superficial artifacts, including some that might have been introduced at the time of sampling. The analysis of MD fibers requires that the patient meets the case definition with the key diagnostic criterion of having colored, white, or black filaments protruding from or embedded in skin, and the correct specimens must be collected.

Fibers that are embedded in deeper layers of skin or that are firmly attached, originating underneath the stratum corneum and projecting either outward to the surface or inward into the dermis, are the only specimens that are suitable for fiber analysis. Most often, MD fibers are present as inclusions in callus material that resembles scabs. These can be removed for analysis by a health care practitioner, or in rare cases patient-supplied specimens of calluses can contain fibers suitable for analysis, provided that calluses composed of skin and fibers are embedded throughout the specimen. Histological sectioning and staining to detect keratin and collagen can visually and chemically determine the keratin and collagen nature of these fibers.^{7,83}

When diagnosing mental illness, it is imperative first to determine if there is an underlying cause of the psychiatric symptom, such as an infection. None of the case studies reviewed in this paper or the research studies involving larger cohorts of MD patients looked adequately for infections, in particular LD. Science has to be reproducible, and there has to be enough detail provided in the methodology description for the study to be replicated. This was not the case for detecting LD in many of the case studies. Borrelia spirochetes are readily detectable in MD tissue, but sensitive and specific methods are required.^{7,87} Although sensitive and specific direct-detection methods, such as antigen detection, culture of Borrelia spirochetes, and PCR detection of Borrelia DNA, exist, these methods are not standardized, and vary in sensitivity and specificity.^{104,105} They are not recommended by the CDC, which only endorses two-tier serological LD testing.7,87,106 Unfortunately, two-tier serological testing for LD, although specific for Bbss, lacks sensitivity and is little better than a coin toss in detecting LD.^{107,108}

False negatives can occur when using two-tier testing for a number of reasons, including the fact that some patients with known LD are seronegative.^{107,109} In addition, there is significant genetic diversity in Borrelia spp. capable of causing LD and LD-like illnesses, but commercial two-tier testing is based on the antigens of one laboratory strain, and testing may not detect other Borrelia species.¹¹⁰⁻¹¹² The fact that the CDC does not consider any direct detection method, not even culture, as being diagnostic for LD as proof of infection is unjustifiable. It should be noted that culture is considered to be the gold standard for detection of organisms by the American Society for Microbiology.¹¹³ The reluctance of the CDC to accept more sensitive testing methods for LD makes the evidence showing the association between LD and MD controversial.^{7,87} Those who maintain that MD is a form of DOP or DI and rely on the two-tier test for Borrelia detection claim that studies supporting an infectious etiology and an association with LD are flawed, 72,75 yet these critics have not used adequate methodologies, and by failing to do so have not proved that methods for detecting Borrelia spp. used in more sophisticated studies are unreproducible or false.

Patients diagnosed with DOP in case studies are frequently prescribed antipsychotic medication with potentially serious side effects.30 These patients are often talked into taking antipsychotic medication by health care providers using deceptive unethical dialogue, which can compromise patient autonomy.41,43,50,54,60,114 Many published articles mentioning MD make claims that antipsychotic drugs are effective treatment for MD, but careful review of the literature suggests otherwise. Two systematic reviews concerning the use of these medications to treat DI, DOP, or DP cases conclude that treatment efficacy was unproven.^{115,116} In many of the case studies reviewed in this paper, authors claimed that antipsychotics were used to treat MD cases, yet the patients received treatment in addition to antipsychotic drugs, including antibiotics, wound dressings, antiseptics, and antipruritic drugs.^{59,65,66} Therefore, it is not certain which treatments were providing benefit, as the studies were uncontrolled. In fact, one study reported complete remission using antibiotics and not with antipsychotics.65

Antipsychotic medications can have off-label effects, such as reduced growth of parasites and anti-pruritic properties.¹¹⁷ Evidence showing an association between antipsychotic treatment in DI, DOP, or DP patients and resolution of symptoms or benefit is very limited and is more limited in MD cases. There has been only one randomized, double-blind,

placebo-controlled study that evaluated the effectiveness of the antipsychotic drug pimozide.¹¹⁸ This study of a small cohort of eleven DI patients reported that pimozide was better than placebo at controlling formication, but was not better at controlling delusions of vermin infestation or excoriation.¹¹⁸ One study of 14 DI/DOP/DP patients reported that although seven patients remained in remission 19–48 months after pimozide treatment, four patients had no response to this antipsychotic medication.¹¹⁹ The variation seen in reported effectiveness in this study and the various studies reviewed here may have arisen from the fact that patients diagnosed with DI are a heterogeneous group of individuals, some of whom are truly delusional and some of whom are not.

Recent studies using advanced brain magnetic resonance imaging (MRI) technology have found that patients diagnosed with DI have significant gray-matter changes that differ from findings in both patients with nonsomatic delusions and healthy controls.^{120–122} These MRI abnormalities involve altered cortical thickness and surface area in various parts of the brain, indicating that selective delusional symptoms in patients may be based on specific somatic brain alterations. It is tempting to speculate that these brain alterations are related to spirochetal infection in MD, either via direct brain invasion or an inflammatory response in genetically susceptible individuals.^{123,124} The intriguing link between spirochetal infection and brain pathology detected by advanced imaging methods merits further study.

Conclusion

The history of MD has taught us that scientific evidence must be carefully considered before a disease is written off as a purely psychiatric disorder. Delusional disorder is a diagnosis of exclusion that requires clinical judgment, and all underlying causes for delusional symptoms need to be ruled out before jumping to erroneous conclusions. Medical practitioners continue to consider MD a delusional disorder, although studies have shown that MD is strongly associated with spirochetal infection. According to the best-available scientific evidence, MD should be considered a dermopathy associated with tick-borne disease. Further study of the genetics, pathogenesis, and treatment of MD is warranted.

Acknowledgments

The authors thank Jesus Walker-Salas, Diana Canchola and Jeannie Ramos for technical assistance. This work was supported in part by a grant from the Lindorf Family Foundation, Newark, OH.

Disclosure

The authors report no conflicts of interest in this work.

References

- Savely G, Leitao MM. Skin lesions and crawling sensations: disease or delusion? Adv Nurse Pract. 2005;13(5):16–17.
- Savely VR, Leitao MM, Stricker RB. The mystery of Morgellons disease: infection or delusion? Am J Clin Dermatol. 2006;7(1):1–5.
- Savely VR, Stricker RB. Morgellons disease: the mystery unfolds. Expert Rev Dermatol. 2007;2(5):585–591.
- Savely VR, Stricker RB. Morgellons disease: analysis of a population with clinically confirmed microscopic subcutaneous fibers of unknown etiology. *Clin Cosmet Investig Dermatol*. 2010;3:67–78.
- Leland DK. Touched by Lyme: threading your way through Morgellons disease. 2017. Available from: https://www.lymedisease.org/touchedlyme-threading-path-morgellons-disease. Accessed September 9, 2017.
- Middelveen MJ, Stricker RB. Filament formation associated with spirochetal infection: a comparative approach to Morgellons disease. *Clin Cosmet Investig Dermatol*. 2011;4:167–177.
- Middelveen MJ, Stricker RB. Morgellons disease: a filamentous borrelial dermatitis. Int J Gen Med. 2016;9:349–354.
- Kellett CE. Sir Thomas Browne and the disease called Morgellons. Ann Med Hist. 1935;7:467–479.
- 9. Thibierge G. Les acaraphobes. J Prat Rev Gen Clin Ther. 1894;8: 373–376.
- 10. Lee WR. The matchbox sign. Lancet. 1983;2(8347):457-458.
- Wilson JW, Miller HE. Delusion of parasitosis (acarophobia). Arch Derm Syphilol. 1946;54:39–56.
- 12. Raecke J. Uber hypochondrie. Allg Z Psychiatr. 1902;59:319-410.
- Grøn K. Les dermatophobies. Poster presented at: 6th meeting of the Nordic Dermatological Association; August 26–28, 1924; Helsinki, Finland.
- MacNamara ED. Cutaneous and visual hallucinations. *Lancet*. 1928;214:807–808.
- 15. Eller JJ. Neurogenic and psychogenic disorders of the skin. *Med J Rec.* 1929;129:481–485, 554–559, 616–620, 675–679.
- Schwarz H. Circumscripte hypochondrien. *Monatsschr Psychiatr* Neurol. 1929;72:150–164.
- Mallet R, Male P. Délire cénesthesique. Ann Med Psychol (Paris). 1930;88:198–201.
- Vié J. L'idée délirante d'anthropathie interne. Poster presented at: 39th Congress of Alienist Physicians and Neurologists of France; July 22–28, 1935; Brussels, Belgium
- Klauder JV. Psychogenic aspects of skin diseases. J Nerv Ment Dis. 1936;84(3):249–273.
- Ekbom KA. Praeseniler dermat-zooenwahn. Acta Psychiatr Scand. 1938;13:227–259.
- Kohl PK, Winzer I. The 100 years since discovery of *Spirochaeta pallida*. *Hautarzt*. 2005;56(2):112–115.
- 22. Bigger JW. The reliability of the Wassermann test as performed by different pathologists. *J Hyg (Lond)*. 1921;20(4):383–389.
- 23. Gilbert R. Standardization of the Wasserman test. *Am J Public Health Nations Health*. 1930;20(1):47–48.
- Kean WF, Toccio S, Kean M, Rainsford KD. The musculoskeletal abnormalities of the Similaun iceman (Ötzi): clues to chronic pain and possible treatments. *Inflammopharmacology*. 2013;21(1):11–20.
- 25. Marshall WF, Telford SR, Rys PN, et al. Detection of *Borrelia burg-dorferi* DNA in museum specimens of *Peromyscus leucopus*. J Infect Dis. 1994;170(4):1027–32.
- Poinar G. Spirochete-like cells in a Dominican amber *Amblyomma* tick (Arachnida: Ixodidae). *Hist Biol*. 2015;27(5):565–570.
- 27. Emslie-Smith AH. Myiasis, fillan, and the morgellons. Br Med J. 1946;1:962.

- Lyell A. Delusions of parasitosis. J Am Acad Dermatol. 1983;8(6): 895–897.
- 29. Robles DT. Morgellons disease and the 'tweezer sign'. *Clin Exp Dermatol*. 2008;33(6):793–794.
- Freudenmann RW, Lepping P. Delusional infestation. *Clin Microbiol Rev.* 2009;22(4):690–732.
- Freudenmann RW, Kölle M, Schönfeldt-Lecuona C, Dieckmann S, Harth W, Lepping P. Delusional parasitosis and the matchbox sign revisited: the international perspective. *Acta Derm Venereol*. 2010;90(5):517–519.
- 32. Harlan C. Mom fights for answers on what's wrong with her son. 2006. Available from: http://www.post-gazette.com/local/2006/07/23/ Mom-fights-for-answers-on-what-s-wrong-with-her-son/stories/200607230221. Accessed August 4, 2017.
- Pearson ML, Selby JV, Katz KA, et al. Clinical, epidemiologic, histopathologic and molecular features of an unexplained dermopathy. *PLoS One.* 2012;7(1):e29908.
- 34. American Psychiatric Association. *Diagnostic and Statistical Manual of Mental Disorders*. 5th ed. St Louis: APA; 2016.
- Manschreck TC. Delusional disorder: the recognition and management of paranoia. J Clin Psychiatry. 1996;57 Suppl 3:32–38; discussion 49.
- Fennig S, Fochtmann LJ, Bromet EJ. Delusional and shared psychotic disorder. In: Sadock BJ, Sadock VA, editors. *Kaplan and Sadock's Comprehensive Textbook of Psychiatry*. 8th ed. Philadelphia: LWW; 2005:1525–1533.
- Bourgeois JA, Khan RA, Hilty DM. Delusional disorder. 2015. Available from: http://emedicine.medscape.com/article/292991-overview. Accessed September 4, 2017.
- Koblenzer CS. Pimozide at least as safe and perhaps more effective than olanzapine for treatment of Morgellons disease. *Arch Dermatol.* 2006;142(10):1364.
- Koblenzer CS. The challenge of Morgellons disease. JAm Acad Dermatol. 2006;55(5):920–922.
- Waddell AG, Burke WA. Morgellons disease? J Am Acad Dermatol. 2006;55(5):914–915.
- Accordino RE, Engler D, Ginsburg IH, Koo J. Morgellons disease? Dermatol Ther. 2008;21(1):8–12.
- 42. Molyneux J. AKA 'Morgellons'. Am J Nurs. 2008;108(5):25-26.
- 43. Robles DT, Romm S, Combs H, Olson J, Kirby P. Delusional disorders in dermatology: a brief review. *Dermatol Online J*. 2008;14(6):2.
- Lustig A, Mackay S, Strauss J. Morgellons disease as Internet meme. Psychosomatics. 2009;50(1):90.
- Wildner M. [Do they understand Morgellons disease?] Gesundheitswesen. 2009;71(12):795–796. German.
- 46. Fair B. Morgellons: contested illness, diagnostic compromise and medicalisation. *Sociol Health Illn*. 2010;32(4):597–612.
- Halvorson CR. An approach to the evaluation of delusional infestation. *Cutis.* 2012;90(4):E1–E4.
- Schmidt E, Levitt J. Dermatologic infestations. Int J Dermatol. 2012;51(2):131–141.
- Misery L. Morgellons syndrome: a disease transmitted via the media. *Ann Dermatol Venereol.* 2013;140(1):59–62.
- Tey HL, Wallengren J, Yosipovitch G. Psychosomatic factors in pruritus. *Clin Dermatol.* 2013;31(1):31–40.
- Wong JW, Koo JY. Delusions of parasitosis. *Indian J Dermatol.* 2013;58(1):49–52.
- Vulink NC. Delusional infestation: state of the art. Acta Derm Venereol. 2016;96(217):58–63.
- Ferreira BR, Roccia MG, Cardoso JC, et al. History of Morgellons disease: the same name for different psychodermatologic diseases? *Wien Med Wochenschr*. 2017;167(Suppl 1):49–51.
- Murase JE, Wu JJ, Koo J. Morgellons disease: a rapport-enhancing term for delusions of parasitosis. *J Am Acad Dermatol.* 2006;55(5): 913–4.
- Bhandary SK, Peter R, Bhat S. Delusional parasitosis in ENT. Indian J Otolaryngol Head Neck Surg. 2008;60(4):387–9.

- Vila-Rodriguez F, Macewan BG. Delusional parasitosis facilitated by web-based dissemination. *Am J Psychiatry*. 2008;165(12):1612.
- Dovigi AJ. Intraoral Morgellons disease or delusional parasitosis: a first case report. Am J Dermatopathol. 2010;32(6):603–605.
- Freudenreich O, Kontos N, Tranulis C, Cather C. Morgellons disease, or antipsychotic-responsive delusional parasitosis, in an HIV patient: beliefs in the age of the Internet. *Psychosomatics*. 2010;51(6):453–457.
- Harth W, Hermes B, Freudenmann RW. Morgellons in dermatology. J Dtsch Dermatol Ges. 2010;8(4):234–242.
- Reid EE, Lio PA. Successful treatment of Morgellons disease with pimozide therapy. Arch Dermatol. 2010;146(10):1191–1193.
- DeBonis K, Pierre JM. Psychosis, ivermectin toxicity, and "Morgellons disease". *Psychosomatics*. 2011;52(3):295–296.
- Dewan P, Miller J, Musters C, Taylor RE, Bewley AP. Delusional infestation with unusual pathogens: a report of three cases. *Clin Exp Dermatol*. 2011;36(7):745–748.
- Gartner AM, Dolan SL, Stanford MS, Elkins GR. Hypnosis in the treatment of Morgellons disease: a case study. *Int J Clin Exp Hypn*. 2011;59(2):242–249.
- 64. Grosskopf C, Desai B, Stoopler ET. An oral ulceration associated with Morgellons disease: a case report. Oral Surg Oral Med Oral Pathol Oral Radiol Endod. 2011;112(2):e19–e23.
- Robles DT, Olson JM, Combs H, Romm S, Kirby P. Morgellons disease and delusions of parasitosis. *Am J Clin Dermatol.* 2011;12(1):1–6.
- Altunay IK, Ates B, Mercan S, Demirci GT, Kayaoglu S. Variable clinical presentations of secondary delusional infestation: an experience of six cases from a psychodermatology clinic. *Int J Psychiatry Med.* 2012;44(4):335–350.
- Fellner MJ. New findings in delusions of parasitosis. Skinmed. 2012;10(2):72–74.
- Foster AA, Hylwa SA, Bury JE, Davis MD, Pittelkow MR, Bostwick JM. Delusional infestation: clinical presentation in 147 patients seen at Mayo Clinic. *J Am Acad Dermatol*. 2012;67(4):673.e1–10.
- Hylwa SA, Foster AA, Bury JE, Davis MD, Pittelkow MR, Bostwick JM. Delusional infestation is typically comorbid with other psychiatric diagnoses: review of 54 patients receiving psychiatric evaluation at Mayo Clinic. *Psychosomatics*. 2012;53(3):258–265.
- Mortillaro G, Rodgman C, Kinzie E, Ryals S. A case report highlighting the growing trend of Internet-based self-diagnosis of "Morgellon's disease". J La State Med Soc. 2013;165(6):334–336.
- Ranka N, Godse K, Nadkarni N, Patil S, Agarwal S. Morgellons disease: a myth or reality? *Indian Dermatol Online J*. 2016;7(5): 430–432.
- Roncati L, Gatti AM, Pusiol T, Piscioli F, Barbolini G, Maiorana A. The first investigative science-based evidence of Morgellons psychogenesis. *Ultrastruct Pathol.* 2016;40(5):249–253.
- Sandhu RK, Steele EA. Morgellons disease presenting as an eyelid lesion. Ophthal Plast Reconstr Surg. 2016;32(4):e85–e87.
- Mohandas P, Bewley A, Taylor R. Morgellons disease: experiences of an integrated multidisciplinary dermatology team to achieve positive outcomes. *J Dermatolog Treat*. Epub 2017 Jul 14.
- Ohn J, Park SY, Moon J, Choe YS, Kim KH. Morgellons disease. Ann Dermatol. 2017;29(2):223–225.
- Shah R, Taylor RE, Bewley A. Exploring the psychological profile of patients with delusional infestation. *Acta Derm Venereol*. 2017;97(1):98–101.
- Cargnello JA, Powell JJ, Thompson RP, Crocker PR, Watt F. Elemental hair analysis using nuclear microscopy and X-ray energy dispersive spectroscopy. *Analyst.* 1995;120:783–787.
- Kruszelnicki KS. Dental floss 1. 2001. Available from: http://www.abc. net.au/science/articles/2001/03/30/268342.htm. Accessed September 9, 2017.
- Böer A, Bresch M, Dayrit J, Falk TM. Erythema migrans: a reassessment of diagnostic criteria for early cutaneous manifestations of borreliosis with particular emphasis on clonality investigations. *Br J Dermatol.* 2007;156(6):1263–1271.

- Stricker RB, Middelveen MJ. Morgellons disease: more questions than answers. *Psychosomatics*. 2012;53(5):504–505.
- Harvey WT, Bransfield RC, Mercer DE, Wright AJ, Ricchi RM, Leitao MM. Morgellons disease, illuminating an undefined illness: a case series. *J Med Case Rep.* 2009;3:8243.
- Middelveen MJ, Rasmussen EH, Kahn DG, Stricker RB. Morgellons disease: a chemical and light microscopic study. *J Clin Exp Dermatol Res.* 2012;3:140.
- 83. Middelveen MJ, Mayne PJ, Kahn DG, Stricker RB. Characterization and evolution of dermal filaments from patients with Morgellons disease. *Clin Cosmet Investig Dermatol*. 2013;6:1–21.
- Mayne PJ. Clinical determinants of Lyme borreliosis, babesiosis, bartonellosis, anaplasmosis, and ehrlichiosis in an Australian cohort. *Int J Gen Med.* 2015;8:15–26.
- 85. Middelveen MJ, Burugu D, Poruri A, et al. Association of spirochetal infection with Morgellons disease. *F1000Res.* 2013;2:25.
- Mayne P, English JS, Kilbane EJ, Burke JM, Middelveen MJ, Stricker RB. Morgellons: a novel dermatological perspective as the multisystem infective disease borreliosis. *F1000Res*. 2013;2:118.
- Middelveen MJ, Bandoski C, Burke J, et al. Exploring the association between Morgellons disease and Lyme disease: identification of *Borrelia burgdorferi* in Morgellons disease patients. *BMC Dermatol.* 2015;15:1.
- Mursic VP, Wanner G, Reinhardt S, Wilske B, Busch U, Marget W. Formation and cultivation of *Borrelia burgdorferi* spheroplast L-form variants. *Infection*. 1996;24(3):218–226.
- Brorson O, Brorson SH. An in vitro study of the susceptibility of mobile and cystic forms of *Borrelia burgdorferi* to tinidazole. *Int Microbiol*. 2004;7(2):139–142.
- 90. Shah JS. Morgellons disease: chronic form of *Borrelia* infection? Poster presented at: 9th Annual Medical Scientific Conference on Morgellons Disease; April 30–May 1, 2016; Austin, TX.
- Allen L, Saylor-Hefley C. Morgellons under investigation: identification of associated microorganisms by molecular analysis of epithelial samples. Poster presented at: 7th Annual Medical Scientific Conference on Morgellons Disease; March 29–30, 2014; Austin, TX.
- Georgilis K, Peacock M, Klempner MS. Fibroblasts protect the Lyme disease spirochete, *Borrelia burgdorferi*, from ceftriaxone in vitro. *J Infect Dis*. 1992;166(2):440–444.
- Klempner MS, Noring R, Rogers RA. Invasion of human skin fibroblasts by the Lyme disease spirochete *Borrelia burgdorferi*. J Infect Dis. 1993;167(5):1074–1081.
- Chmielewski T, Tylewska-Wierzbanowska S. Interactions between Borrelia burgdorferi and mouse fibroblasts. Pol J Microbiol. 2010;59(3):157–160.
- 95. Bandoski C. Evidence for the presence of human pathogens *Borrelia* and *Helicobacter* in Morgellons patients' skin samples. Poster presented at: 7th Annual Medical Scientific Conference on Morgellons Disease; March 29–30, 2014; Austin, TX.
- Middelveen MJ, Rotaru GM, McMurray JL, et al. Canine filamentous dermatitis associated with *Borrelia* infection. *J Vet Sci Med Diagn*. 2016;5(6):1000212.
- Malane MS, Grant-Kels JM, Feder HM Jr, Luger SW. Diagnosis of Lyme disease based on dermatologic manifestations. *Ann Intern Med.* 1991;114:490–498.
- Vrethem M, Hellblom L, Widlund M, et al. Chronic symptoms are common in patients with neuroborreliosis: a questionnaire follow-up study. *Acta Neurol Scand*. 2002;106(4):205–208.
- Fallon BA, Schwartzberg M, Bransfield R, et al. Late-stage neuropsychiatric Lyme borreliosis: differential diagnosis and treatment. *Psychosomatics*. 1995;36(3):295–300.
- Gao HM, Hong JS. Why neurodegenerative diseases are progressive: uncontrolled inflammation drives disease progression. *Trends Immunol.* 2008;29(8):357–365.
- Bransfield RC. The psychoimmunology of Lyme/tick-borne diseases and its association with neuropsychiatric symptoms. *Open Neurol J.* 2012;6:88–93.

- Kristensson K. Microbes' roadmap to neurons. Nat Rev Neurosci. 2011;12(6):345–357.
- 103. Mattingley DW, Koola MM. Association between Lyme disease and schizoaffective disorder, bipolar type: is it inflammation mediated? *Indian J Psychol Med.* 2015;37(2):243–246.
- Lange R, Seyyedi S. Evidence of a Lyme borreliosis infection from the viewpoint of laboratory medicine. *Int J Med Microbiol.* 2002;291(33):120–124.
- 105. Schmidt BL. PCR in laboratory diagnosis of human *Borrelia burgdorferi* infections. *Clin Microbiol Rev.* 1997;10(1):185–201.
- US Centers for Disease Control and Prevention. Lyme disease: diagnosis and testing. 2015. Available from: https://www.cdc.gov/lyme/ diagnosistesting/index.html. Accessed September 30, 2017.
- Stricker RB, Johnson L. Serologic tests for Lyme disease: more smoke and mirrors. *Clin Infect Dis.* 2008;47(8):1111–1112.
- Cook MJ, Puri BK. Commercial test kits for detection of Lyme borreliosis: a meta-analysis of test accuracy. *Int J Gen Med.* 2016;9:427–440.
- Dattwyler RJ, Volkman DJ, Luft BJ, Halperin JJ, Thomas J, Golightly MG. Seronegative Lyme disease. N Engl J Med. 1988;319(22): 1441–1446.
- Girard YA, Federova N, Lane RS. Genetic diversity of *Borrelia burgdorferi* and detection of *B. bissettii*-like DNA in serum of north coastal California residents. *J Clin Microbiol.* 2011;49(3):945–954.
- 111. Ogden NH, Margos G, Aanensen DM, et al. Investigation of genotypes of *Borrelia burgdorferi* in *Ixodes scapularis* ticks collected during surveillance in Canada. *Appl Environ Microbiol*. 2011;77(10):3244–3254.
- 112. Péter O, Bretz AG, Bee D. Occurrence of different genospecies of Borrelia burgdorferi sensu lato in Ixodid ticks of Valais, Switzerland. Eur J Epidemiol. 1995;11(4):463–467.
- 113. Wilson ML, Weinstein MP, Barth Reller. Laboratory detection of bacteremia and fungemia. In: Jorgenson JH, Pfaller MA, Carroll KC, et al, editors. *Manual of Clinical Microbiology*. 11th ed. Washington: ASM Press; 2015:15–29.
- Söderfeldt Y, Gross D. Information, consent and treatment of patients with Morgellons disease: an ethical perspective. *Am J Clin Dermatol*. 2014;15(2):71–76.
- Lepping P, Russell I, Freudenmann RW. Antipsychotic treatment of primary delusional parasitosis: systematic review. *Br J Psychiatry*. 2007;191:198–205.
- Sultana A, McMonagle T. Pimozide for schizophrenia or related psychoses. *Cochrane Database Syst Rev* 2000;(2):CD001949.
- 117. Webster JP, Lamberton PH, Donnelly CA, Torrey EF. Parasites as causative agents of human affective disorders? The impact of anti-psychotic, mood-stabilizer and anti-parasite medication on *Toxoplasma gondii*'s ability to alter host behaviour. *Proc Biol Sci* 2006;273(1589):1023–1030.
- Hamann K, Avnstorp C. Delusions of infestation treated by pimozide: a double-blind crossover clinical study. *Acta Derm Venereol*. 1982;62(1):55–58.
- 119. Lindskov R, Baadsgaard O. Delusions of infestation treated with pimozide: a follow-up study. *Acta Derm Venereol*. 1985;65(3):267–270.
- Eccles JA, Garfinkel SN, Harrison NA, et al. Sensations of skin infestation linked to abnormal frontolimbic brain reactivity and differences in self-representation. *Neuropsychologia*. 2015;77:90–6.
- 121. Hirjak D, Huber M, Kirchler E, et al. Cortical features of distinct developmental trajectories in patients with delusional infestation. *Prog Neuropsychopharmacol Biol Psychiatry*. 2017;76:72–79.
- 122. Huber M, Wolf RC, Lepping P, et al. Regional gray matter volume and structural network strength in somatic vs. non-somatic delusional disorders. *Prog Neuropsychopharmacol Biol Psychiatry*. Epub 2017 Nov 24.
- Livengood JA, Gilmore RD Jr. Invasion of human neuronal and glial cells by an infectious strain of *Borrelia burgdorferi*. *Microbes Infect*. 2006;8(14–15):2832–2840.
- Fallon BA, Levin ES, Schweitzer PJ, Hardesty D. Inflammation and central nervous system Lyme disease. *Neurobiol Dis.* 2010;37(3): 534–541.

Clinical, Cosmetic and Investigational Dermatology

Publish your work in this journal

Dovepress

Clinical, Cosmetic and Investigational Dermatology is an international, peer-reviewed, open access, online journal that focuses on the latest clinical and experimental research in all aspects of skin disease and cosmetic interventions. This journal is included on PubMed. The manuscript management system is completely online and includes a very quick and fair peer-review system, which is all easy to use. Visit http://www.dovepress.com/testimonials.php to read real quotes from published authors

Submit your manuscript here: https://www.dovepress.com/clinical-cosmetic-and-investigational-dermatology-journal